



This bright (hyper-echoic) spot is a "stone" in the bile duct of a horses liver



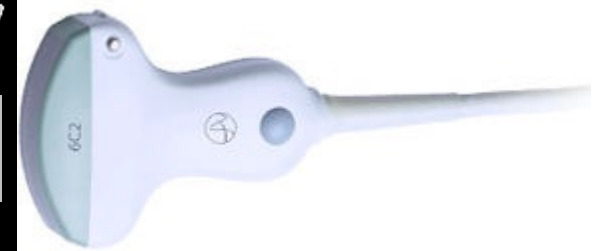

Since the ultrasound waves cannot pass through the "stone" the lack of sound waves create an "acoustical shadow"